

Auteurs: Akpadjan F, Adégbidi H, Attinsounon C A, Koudoukpo C, **Dégboé B**, Agbessi N, Atadokpèdé F.

Titre: A case of reccuring giant condyloma of vulva in infant without sexual abuse successfully treated with electrocoagulation in Benin.

Référence : The Pan African Medical Journal. 2017; 27:159. **Facteur d'impact** 2015-2016 : **0,33**

URL de l'article <http://www.panafrican-med-journal.com/content/article/27/159/full>

DOI: **10.11604/pamj.2017.27.159.11998**

Type de revue : Indexée dans: DOAJ, AIM, Google Scholar, AJOL, EBSCO, Scopus, Embase, IC, HINARI, Global Health, PubMed Central, PubMed/Medline

ISSN de la revue : 1937- 8688

Site web de la revue : www.panafrican-med-journal.com

Copyright The Pan African Medical Journal

NLM Catalog

NLM Catalog

Advanced

Search

Help



COVID-19 Information

[Public health information \(CDC\)](#) | [Research information \(NIH\)](#) | [SARS-CoV-2 data \(NCBI\)](#) | [Prevention and treatment information \(HHS\)](#) | [Español](#)

Full

Send to

NLM Holdings in LocatorPlus

The Pan African medical journal

NLM Title Abbreviation: Pan Afr Med J
Title(s): The Pan African medical journal.
Other Title(s): PAMJ
Publication Start Year: 2008
Country of Publication: Uganda
Publisher: Kampala, Uganda : African Field Epidemiology Network
Language: English
ISSN: 1937-8688 (Electronic)
LCCN: 2007212849
Electronic Links: <http://www.panafrican-med-journal.com>
<https://www.ncbi.nlm.nih.gov/pmc/journals/1327/>
In: MEDLINE: v4, 2010-
 PubMed: v1, 2008-
 PMC
Current Indexing Status: Currently indexed for MEDLINE.
Current Subset: Index Medicus
MeSH: Africa
 Medicine*
Broad Subject Term(s): Medicine
Publication Type(s): Periodical
Notes: Description based on: 2008, 1:1; title from HTML header (publisher's Web site, viewed Nov. 4, 2009).
 Latest issue consulted: 2009, 3:11 (viewed Nov. 4, 2009).
 Mode of access: World Wide Web.
Other ID: (OCoLC)182727268
NLM ID: [101517926](#) [Serial]

PubMed Search Builder

Add to search builder

Search PubMed

Recent Activity

Turn Off Clear

- Q pan African medical journal (5) NLM Catalog

- Q [medecine et sante tropicales](#) (7) NLM Catalog

- Q [bulletin de la societe de pathologie exotique](#) (11) NLM Catalog

- Q [journal of medicine and medical sciences](#) (17881) NLM Catalog

- Q [BAOJ Dermatology](#) (0) NLM Catalog

See more...

Pan African Medical Journal

Journal Home > Vol 28, No 1 (2017)

Log in or Register to get access to full text downloads.

Username

Password

Remember me

Login

or [Register](#)



[JOURNAL HOME](#)

[ABOUT THIS JOURNAL](#)

[ADVANCED SEARCH](#)

[CURRENT ISSUE](#)

[ARCHIVES](#)



We publish original scientific studies, comments on current health initiatives, project and work reports, personal experiences, reviews of current health initiatives, educational articles and paper commenting on clinical, social, political, economical and all other factors affecting health. We are particularly interested in receiving articles and comments reflecting the point of view and experience of professionals working in Africa related to the impact of current public health initiatives on their daily routine. The Journal is available online here: www.panafrican-med-journal.com/

Vol 28, No 1 (2017)

[Open Access](#) [Subscription or Fee Access](#)

Table of Contents

Articles

[Evaluation of antibiotic self-medication among outpatients of the state university hospital of Port-Au-Prince, Haiti: a cross-sectional study](#)

Kenny Moise, Joseph Junior Bernard, Jean Hugues Henrys

<http://dx.doi.org/10.11604/pamj.2017.28.4.12589>

[EMAIL FREE FULL TEXT](#)

[DOWNLOAD FULL TEXT](#)

[Trauma: a major cause of death among surgical inpatients of a Nigerian tertiary hospital](#)

Onyeunam Ngozi Ekeke, Kelechi Emmanuel Okonta

<http://dx.doi.org/10.11604/pamj.2017.28.6.10690>

[EMAIL FREE FULL TEXT](#)

[DOWNLOAD FULL TEXT](#)

[The incidence of first-line antiretroviral treatment changes and related factors among HIV-infected sex workers in Nairobi, Kenya](#)

Frank Ndaks Ndakala, Julius Otieno Oyugi, Margaret Ng'wono Oluka, Joshua Kimani, Georg Martin Norbert Behrens

<http://dx.doi.org/10.11604/pamj.2017.28.7.10885>

[EMAIL FREE FULL TEXT](#)

[DOWNLOAD FULL TEXT](#)

ISSN: 1937-8688

HOW TO USE AJOL...

- [for Researchers](#)
- [for Librarians](#)
- [for Authors](#)
- [FAQ's](#)
- [More about AJOL](#)
- [AJOL's Partners](#)
- [Terms and Conditions of Use](#)
- [Contact AJOL](#)
- [News](#)

OTHER RESOURCES...

- [for Researchers](#)
- [for Journals](#)
- [for Authors](#)
- [for Policy Makers](#)
- [about Open Access](#)
- [Journal Quality](#)

521 African Journals

- [Browse By Category](#)
- [Browse Alphabetically](#)
- [Browse By Country](#)
- [List All Titles](#)
- [Free To Read Titles](#)

Featuring journals from 32 Countries:

- [Algeria](#) (5)
- [Benin](#) (2)
- [Botswana](#) (3)
- [Burkina Faso](#) (3)
- [Cameroon](#) (8)
- [Congo, Republic](#) (1)
- [Côte d'Ivoire](#) (4)
- [Egypt, Arab Rep.](#) (14)
- [Eritrea](#) (1)
- [Ethiopia](#) (30)
- [Ghana](#) (27)
- [Kenya](#) (29)
- [Lesotho](#) (1)
- [Libya](#) (2)
- [Madagascar](#) (1)
- [Malawi](#) (4)
- [Mauritius](#) (3)
- [Mozambique](#) (1)
- [Nigeria](#) (221)
- [Rwanda](#) (3)
- [Senegal](#) (6)
- [Sierra Leone](#) (1)
- [South Africa](#) (96)
- [South Sudan](#) (1)
- [Sudan](#) (3)
- [Swaziland](#) (3)
- [Tanzania](#) (19)
- [Togo](#) (1)
- [Tunisia](#) (2)
- [Uganda](#) (12)
- [Zambia](#) (2)
- [Zimbabwe](#) (12)

[Like](#) 6.8K [Share](#)

A case of reccuring giant condyloma of vulva in infant without sexual abuse successfully treated with electrocoagulation in Benin

[Fabrice Akpadjan](#),^{1,&} [Hugues Adégbidi](#),¹ [Cossi Angelo Attinsounon](#),² [Christiane Koudoukpo](#),³ [Bérénice Dégoé](#),¹ [Nadège Agbessi](#),³ and [Félix Atadokpèdè](#)¹

¹Dermatology-Venereology, Faculty of Health, Cotonou, University of Abomey-Calavi, R. Benin

²Infectious Diseases, Faculty of Medicine of Parakou, University of Parakou, R. Benin

³Dermatology-Venereology Faculty of Medicine of Parakou, University of Parakou, R. Benin

&Corresponding author: Fabrice Akpadjan, Dermatology-Venereology, Faculty of Health, Cotonou, University of Abomey-Calavi, R. Benin

Received 2017 Feb 14; Accepted 2017 May 31.

[Copyright](#) © Fabrice Akpadjan et al.

The Pan African Medical Journal - ISSN 1937-8688. This is an Open Access article distributed under the terms of the Creative Commons Attribution License which permits unrestricted use, distribution, and reproduction in any medium, provided the original work is properly cited.

Abstract

[Go to:](#) [Go to:](#)

We report here a case of giant vulval condyloma in a two-year-old infant infected by her “baby sitter” without sexual abuse. Treated by surgical excision coupled with electrocoagulation, it was noted a rapid recurrence two weeks after treatment requiring a second electrocoagulation session. More than a year later, no lesion was noted, thus demonstrating therapeutic success. The unavailability of imiquimod in our context requires a systematic use of invasive treatment regardless of the age of the patient.

Keywords: Giant condyloma, infant, electrocoagulation, Benin, West Africa

Introduction

[Go to:](#) [Go to:](#)

Adult’s anogenital condylomas are among the most frequent sexually transmitted diseases (STDs) [1]. These are benign lesions, associated in nearly 90% with human papillomavirus (HPV) genotypes 6 and 11 [2]. Studies have shown that oncogenic genotypes 16 and 18 may be associated with condylomatous lesions in nearly 12% of cases [3]. On the other hand, the sexual transmission of the ano-genital condylomata to children is much debated [4]. Clinically, it is not always easy to distinguish anogenital localization of warts from true condylomata acuminata (CA). Several studies have shown that sexual abuse is involved in 3 to 35% of cases of anogenital warts in children [5, 6]. The likelihood of sexual abuse increases with the age of the child. Thus, the positive predictive value of condylomas would be 36% between 4 and 8 years and 70% after 8 years [7]. The majority of anogenital condylomata in children would therefore be non-sexual transmission, whether by auto-inoculation, hetero-inoculation or through infected objects [5]. We report here a case of giant vulvar acuminate condyloma in a two-year infant noted without sexual abuse.

Patient and observation

[Go to:](#) [Go to:](#)

The case is about a female infant of two years brought into consultation in July 2015 by her mother because of a vulvar, asymptomatic lesions evolving for about 06 weeks, with a progressive and rapid increase in size. No prior treatment had been made before her admission. Clinical examination showed

Case report

A case of recurring giant condyloma of vulva in infant without sexual abuse successfully treated with electrocoagulation in Benin



CrossMark

Fabrice Akpadjan^{1,&}, Hugues Adégbidi¹, Cossi Angelo Attinsounon², Christiane Koudoukpo³, Bérénice Dégoé¹, Nadège Agbessi³, Félix Atadokpèdè¹

¹Dermatology-Venereology, Faculty of Health, Cotonou, University of Abomey-Calavi, R. Benin, ²Infectious Diseases, Faculty of Medicine of Parakou, University of Parakou, R. Benin, ³Dermatology-Venereology Faculty of Medicine of Parakou, University of Parakou, R. Benin

[&]Corresponding author: Fabrice Akpadjan, Dermatology-Venereology, Faculty of Health, Cotonou, University of Abomey-Calavi, R. Benin

Key words: Giant condyloma, infant, electrocoagulation, Benin, West Africa

Received: 14/02/2017 - Accepted: 31/05/2017 - Published: 30/06/2017

Abstract

We report here a case of giant vulval condyloma in a two-year-old infant infected by her "baby sitter" without sexual abuse. Treated by surgical excision coupled with electrocoagulation, it was noted a rapid recurrence two weeks after treatment requiring a second electrocoagulation session. More than a year later, no lesion was noted, thus demonstrating therapeutic success. The unavailability of imiquimod in our context requires a systematic use of invasive treatment regardless of the age of the patient.

Pan African Medical Journal. 2017; 27:159 doi:10.11604/pamj.2017.27.159.11998

This article is available online at: <http://www.panafrican-med-journal.com/content/article/27/159/full/>

© Fabrice Akpadjan et al. The Pan African Medical Journal - ISSN 1937-8688. This is an Open Access article distributed under the terms of the Creative Commons Attribution License (<http://creativecommons.org/licenses/by/2.0>), which permits unrestricted use, distribution, and reproduction in any medium, provided the original work is properly cited.

Introduction

Adult's anogenital condylomas are among the most frequent sexually transmitted diseases (STDs) [1]. These are benign lesions, associated in nearly 90% with human papillomavirus (HPV) genotypes 6 and 11 [2]. Studies have shown that oncogenic genotypes 16 and 18 may be associated with condylomatous lesions in nearly 12% of cases [3]. On the other hand, the sexual transmission of the ano-genital condylomata to children is much debated [4]. Clinically, it is not always easy to distinguish anogenital localization of warts from true condylomata acuminata (CA). Several studies have shown that sexual abuse is involved in 3 to 35% of cases of anogenital warts in children [5, 6]. The likelihood of sexual abuse increases with the age of the child. Thus, the positive predictive value of condylomas would be 36% between 4 and 8 years and 70% after 8 years [7]. The majority of anogenital condylomata in children would therefore be non-sexual transmission, whether by auto-inoculation, hetero-inoculation or through infected objects [5]. We report here a case of giant vulvar acuminata condyloma in a two-year infant noted without sexual abuse.

Patient and observation

The case is about a female infant of two years brought into consultation in July 2015 by her mother because of a vulvar, asymptomatic lesions evolving for about 06 weeks, with a progressive and rapid increase in size. No prior treatment had been made before her admission. Clinical examination showed a vegetative tumor with a verrucous surface of 3 cm by 1.5 cm on the lower half of the cutaneous part of the large left lip (Figure 1). Examination of the anal margin found three tumor lesions of small size estimated in millimeter (about 1 to 3 mm), of a pinkish color, with a verrucous surface. They were the same lesions as that of the vulva but in miniature (Figure 2). Clinical examination of the rest of the tegument did not objectify any verrucous lesion; on the gynecological level, there was no sign of maltreatment (the hymen was intact, no obvious vulvar scar). In addition, the dermatological examination of her mother was showed no particular sign. An in-depth interrogation made it possible to identify the source person. It was the baby sitter in whom the clinical examination found multiple verrucous lesions of the hands and some condylomatous lesions of the pubis. Syphilitic and retroviral serology were requested in the infant and turned out to be negative. From a therapeutic point of view, despite the very young age of the patient and in the absence of alternative treatment, we carried out a surgical excision associated with electrocoagulation, under double local anesthesia (lidocaine cream and in subcutaneous injection) (Figure 3). The evolution was marked by a rapid recurrence in two weeks with the appearance of six small wart lesions located around the postoperative scar of the initial vulvar lesion (Figure 4). A second electrocoagulation proved mandatory. Six months later, the patient was reviewed and was observed to bear a vulvar hypertrophic scar without a condylomatous lesion (Figure 5). A local treatment with betamethasone ointment was established and nine months later, the hypertrophic scar disappeared (Figure 6). Thus, one and a half years after the second surgical operation, a complete cure was observed without any new recurrence.

Discussion

Condylomas are subsequent to an infection of the keratinocytes by HPV, a DNA virus. In adults, transmission is essentially sexual. In

children, three modes of transmission exist: perinatal (in utero and during delivery), horizontal (self- and hetero-inoculation known as "innocent") and in sexual abuse [8]. Therefore, the discovery of condylomata acuminata (CA) in children requires a precise investigation in order to determine the mode of contamination and to rule out the hypothesis of sexual abuse. Children of all ages can develop CA, with a peak between zero and four years old. Girls are twice as often affected as boys [6]. Our observation well confirms this assertion. Giant condylomas in immunocompetent infants are rare. Their management is also problematic due to their young age and the therapeutic methods available, especially in Africa and most particularly in Benin where access to imiquimod and to liquid nitrogen is almost impossible. Skowron and al. [9] successfully treated a case of ano-genital CA in a 10-month-old boy with imiquimod in local daily application. Maha and al. [10] successfully treated a case of papular peri-anal condylomas of the infant with 5% salicylated vaseline. The rapid recurrence observed in our patient was probably related to subclinical lesions prior to the first surgical procedure. The literature confirms this hypothesis because it has been shown that most therapeutic methods used in adults (cryotherapy, laser vaporization, electrodestruction, salicylic acid, surgical excision, podophyllotoxin) are associated with high rates of recurrence through persistence of infected cells with HPV around visible lesions [11]. With our patient, the contamination was by hetero-inoculation (by her baby sitter). It was certainly a transmission through her hand during the child's toilet or through various objects. This poses a public health problem because most modern households have female servants to care for children. In view of this mode of contamination of HPV, it is necessary to make our populations aware of the danger or risk involved if we are not in the same time concerned about the health of our servants. Adégbidi and al. [12] in Benin published a first case of condylomata acuminata in a 16-month-old boy in which a sexual abuse by the domestic was strongly suspected without any formal evidence. Dahmani and al. [13] published in Algeria, recently in 2016, a case of ano-genital warts in an 11-year-old girl following sexual abuse.

Conclusion

The interest of our observation lies in the rarity of giant condylomas in infants, the therapeutic method used successfully, the absence of recurrence after more than one year, the non-sexual contamination of these condylomas in an immunocompetent patient. Moreover, this study shows the necessity to make available the therapeutic means less or not invasive for the management of these cases. It is also important to ensure the medical supervision of house workers because the health of the whole family depends on it.

Competing interests

The authors declare no competing interests.

Authors' contributions

FA et CAA: wrote the manuscript; HA: Review of literature and proofreading; BD, CK, NA et FA: proofreading. All authors have read and agreed to the final version of this manuscript.

Figures

Figure 1: Giant vulvar condyloma

Figure 2: Condylomatous lesions of the anal margin associated with the giant condyloma

Figure 3: Immediate post-operative wound

Figure 4: Two weeks after the first operation: recurrence

Figure 5: Six months postoperative: hypertrophic scar

Figure 6: Eighteen months postoperative: good healing without recurrence

References

1. Simms I, Fairley CK. Epidemiology of genital warts in England and Wales: 1971 to 1994. *Genitourin Med.* 1997; 73(5): 365-7. **PubMed | Google Scholar**
2. Brown DR, Schroeder JM, Bryan JT, Stoler MH, Fife KH. Detection of multiple human papillomavirus types in condylomata acuminata lesions from otherwise healthy and immunosuppressed patients. *J Clin Microbiol.* 1999; 37(10): 3316-22. **PubMed | Google Scholar**
3. Aubin F, Prétet JL, Jacquard AC, Saunier M, Carcopino X, Jaroud F et al. Human papillomavirus genotype distribution in external acuminata condylomata: a large French National Study (EDiTH IV). *Clin Infect Dis.* 2008; 47(5): 610-5. **PubMed | Google Scholar**
4. Fischer G. Anogenital warts in children. *Pediatr Dermatol.* 2006 May-Jun; 23(3): 291-3. **PubMed | Google Scholar**
5. Sinal SH, Woods CR. Human papillomavirus infections of the genital and respiratory tracts in young children. *Semin Pediatr Infect Dis.* 2005; 16(4): 306-16. **PubMed | Google Scholar**
6. Marcoux D, Nadeau K, McCuaig C, Powell J, Oigny LL. Pediatric ano-genital warts: a 7-year review of children referred to tertiary-care hospital in Montreal, Canada. *Pediatr Dermatol.* 2006; 23(3): 199-207. **PubMed | Google Scholar**
7. Sinclair KA, Woods CR, Kirse DJ, Sinal SH. Anogenital and respiratory tract human papillomavirus infections among children: age, gender, and potential transmission through sexual abuse. *Pediatrics.* 2005; 116(4): 815-25. **PubMed | Google Scholar**
8. Boralevi F. Condylomes de l'enfant. *Ann Dermatol Venerol.* 2004; 131(10): 913-9. **PubMed | Google Scholar**
9. Skowron D, Raouly M, Skowron F. Condylomes acuminés du nourrisson traités par imiquimod local. *Ann Dermatol Venerol.* 2010; 137(10): 622-25. **PubMed | Google Scholar**
10. Maha MA, Karima S. Condylomes anaux de l'enfant. *Pan Afr Med J.* 2014; 17: 1. **Google Scholar**
11. Edwards L, Ferenczy A, Eron L, Baker D, Owens ML, Fox TL et al. Self-administered topical 5% imiquimod cream for external anogenital warts HPV Study Group. *Human papillomavirus. Arch Dermatol.* 1998; 134(1): 25-30. **PubMed | Google Scholar**
12. Adégbidi H, Atadokpède F, Yédomon HG, doAngo-Padonou F. Les condylomes acuminés génitaux chez un nourrisson de sexe masculin: abus sexuel ou non? *Journal de la Société de Biologie Clinique.* 2008; 12: 17-18. **Google Scholar**
13. Dahmani B, Bouchennack K, BoudgheneStambouli O. Les condylomes ano-génitaux chez l'enfant; Ne pas méconnaître l'abus sexuel. *Ann Dermatol Venerol.* 2016; 143(4S1): S40. **PubMed | Google Scholar**



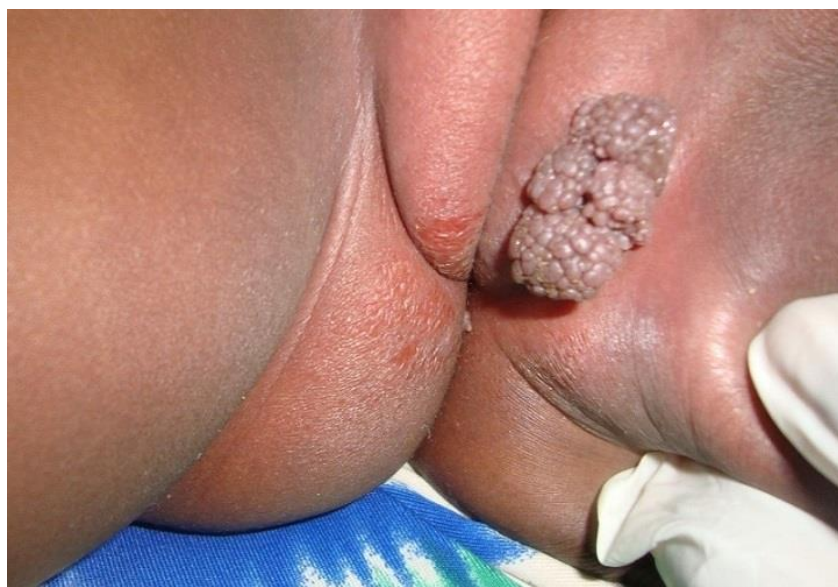

Figure 1: Giant vulvar condyloma



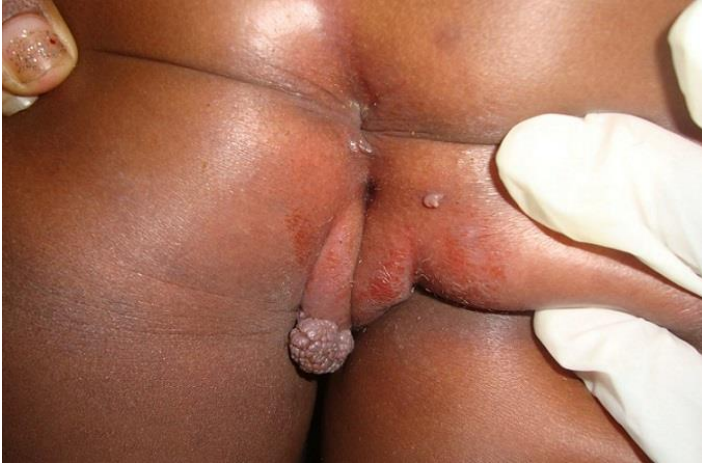

Figure 2: Condylomatous lesions of the anal margin associated with the giant condyloma



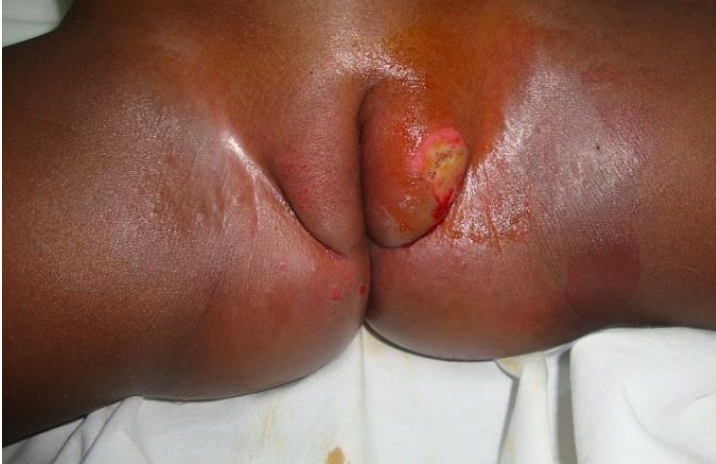

Figure 3: Immediate post-operative wound



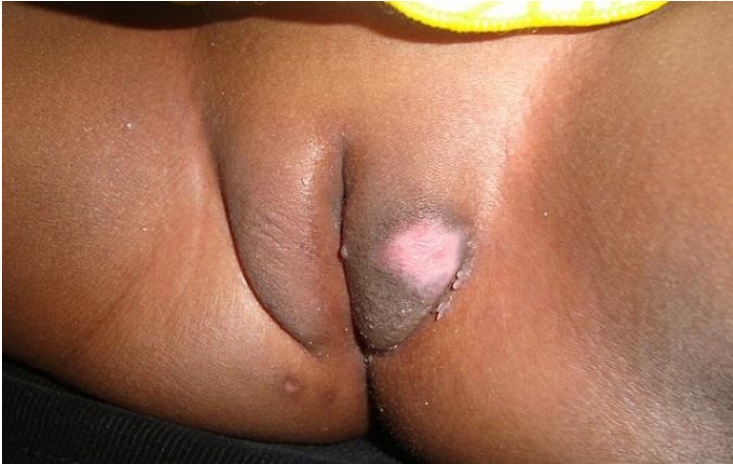

Figure 4: Two weeks after the first operation: recurrence



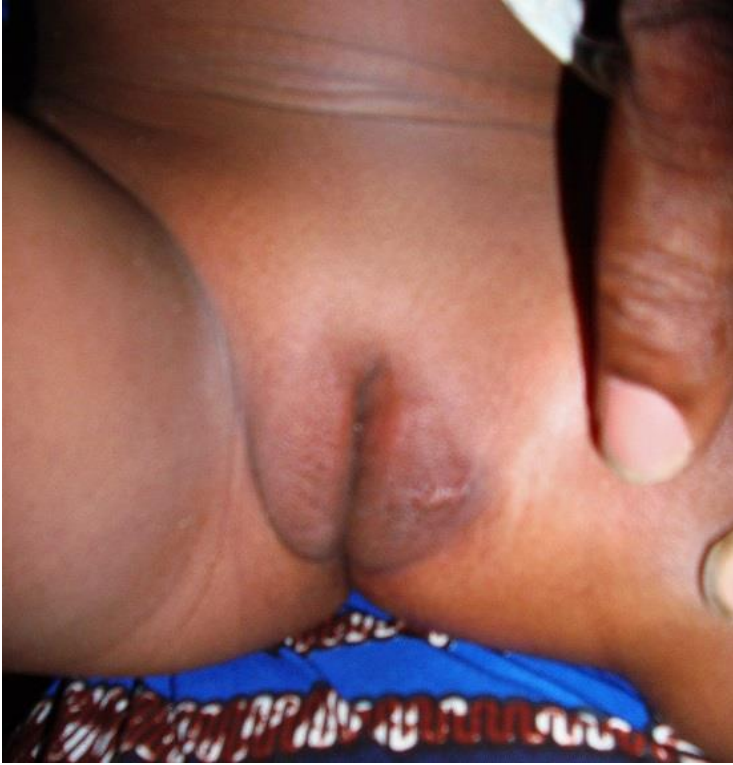

Figure 5: Six months postoperative: hypertrophic scar



Figure 6: Eighteen months postoperative: good healing without recurrence